

CT contrast predicts pancreatic cancer treatment response to verteporfin-based photodynamic therapy

This content has been downloaded from IOPscience. Please scroll down to see the full text.

2014 Phys. Med. Biol. 59 1911

(<http://iopscience.iop.org/0031-9155/59/8/1911>)

View [the table of contents for this issue](#), or go to the [journal homepage](#) for more

Download details:

IP Address: 142.157.69.80

This content was downloaded on 20/03/2014 at 17:02

Please note that [terms and conditions apply](#).

CT contrast predicts pancreatic cancer treatment response to verteporfin-based photodynamic therapy

Michael Jermyn^{1,6}, Scott C Davis¹, Hamid Dehghani²,
Matthew T Huggett³, Tayyaba Hasan⁴, Stephen P Pereira³,
Stephen G Bown⁵ and Brian W Pogue^{1,6}

¹ Thayer School of Engineering, Dartmouth College, Hanover, NH-03755, USA

² School of Computer Science, University of Birmingham, Edgbaston, Birmingham B15 2TT, UK

³ UCL Institute for Liver and Digestive Health, London NW3 2PG, UK

⁴ Wellman Center for Photomedicine, Massachusetts General Hospital, Boston, MA 02114, USA

⁵ National Medical Laser Centre, University College London, London W1W 7EJ, UK

E-mail: michael.jermyn@dartmouth.edu and Brian.W.Pogue@dartmouth.edu

Received 24 October 2013, revised 21 November 2013

Accepted for publication 27 January 2014

Published 20 March 2014

Abstract

The goal of this study was to determine dominant factors affecting treatment response in pancreatic cancer photodynamic therapy (PDT), based on clinically available information in the VERTPAC-01 trial. This trial investigated the safety and efficacy of verteporfin PDT in 15 patients with locally advanced pancreatic adenocarcinoma. CT scans before and after contrast enhancement from the 15 patients in the VERTPAC-01 trial were used to determine venous-phase blood contrast enhancement and this was correlated with necrotic volume determined from post-treatment CT scans, along with estimation of optical absorption in the pancreas for use in light modeling of the PDT treatment. Energy threshold contours yielded estimates for necrotic volume based on this light modeling. Both contrast-derived venous blood content and necrotic volume from light modeling yielded strong correlations with observed necrotic volume ($R^2 = 0.85$ and 0.91 , respectively). These correlations were much stronger than those obtained by correlating energy delivered versus necrotic volume in the VERTPAC-01 study and in retrospective analysis from a prior


⁶ Authors to whom any correspondence should be addressed.



Content from this work may be used under the terms of the [Creative Commons Attribution 3.0 licence](https://creativecommons.org/licenses/by/3.0/). Any further distribution of this work must maintain attribution to the author(s) and the title of the work, journal citation and DOI.

clinical study. This demonstrates that contrast CT can provide key surrogate dosimetry information to assess treatment response. It also implies that light attenuation is likely the dominant factor in the VERTPAC treatment response, as opposed to other factors such as drug distribution. This study is the first to show that contrast CT provides needed surrogate dosimetry information to predict treatment response in a manner which uses standard-of-care clinical images, rather than invasive dosimetry methods.

Keywords: photodynamic therapy, dosimetry, NIRFAST, optical modeling

 Online supplementary data available from stacks.iop.org/PMB/59/1911/mmedia

(Some figures may appear in colour only in the online journal)

1. Introduction

Pancreatic cancer is the fourth leading cause of cancer-related death in the United States (Hariharan *et al* 2008), with an estimated 37 390 deaths from the disease in 2012. The overall 5-year survival rate is estimated at 5.8%, and treatment options are limited, with surgical removal as an option for only 15% of patients (Howlader *et al* 2012). Patients unable to undergo surgery are generally treated with chemotherapeutics which offer marginal improvements in survival, and thus an urgent need exists for alternative strategies to treat pancreatic cancer more effectively.

Photodynamic therapy (PDT) is a minimally invasive and nontoxic method of treating cancer using the interaction of light and a photosensitizer, in the presence of oxygen, to kill tumor cells (Wilson and Patterson 1986). A photosensitizer is a drug, usually injected intravenously, that is activated by a specific wavelength of light. Activation produces singlet oxygen from molecular oxygen which in turn causes necrosis (Weishaupt *et al* 1976). There is also indirect cell death caused by induced hypoxia through tumor vasculature damage. Since the effect is photochemical, rather than thermal, there is no significant damage to connective tissues (Barr *et al* 1987).

There is a thresholding effect in photodynamic therapy for causing cell death, based on the number of photons absorbed by the photosensitizer (Patterson *et al* 1990). It is not plausible to measure this threshold value accurately *in vivo*, due to the complexity of tissue optics and heterogeneity. The degree of necrosis is determined by photosensitizer dose and distribution, light dose, and tissue oxygenation (van Gemert *et al* 1985). When necrosis is achieved, the thresholding effect creates a sharp boundary to the necrotic region (Berenbaum *et al* 1982, Potter 1989). A major hindrance in identifying the appropriate threshold value is the lack of *in vivo* light dosimetry information, due in part to the difficulties associated with finding consistent tissue optical properties (Wilson and Patterson 1986). Furthermore, there are vital structures very close to the pancreas such as the stomach, major blood vessels, biliary tree, and duodenum. Although necrosis has been shown to heal safely in some of these structures, there is a potential risk of significant complications (Bown *et al* 2002). Thus it would be valuable to provide an estimator for patient treatment response to photodynamic therapy based on the threshold of necrosis, with the intent of informing treatment parameters to achieve improved treatment outcomes. There are several examples of using multi-modal imaging for dosimetry applications in photodynamic therapy. Contrast-enhanced MR has been used to assess treatment response based on devascularized tissue (Haider *et al* 2007).

Similarly, MR-based necrosis measurements have been used to correlate energy delivered with the extent of necrosis (Betrouni *et al* 2011). The use of contrast CT information for dosimetry in photodynamic therapy is an application of multi-modal medical imaging for pre-treatment planning with significant potential.

A common reason for surgery not being an option in patients with pancreatic cancer is tumor involvement of major blood vessels, including the superior mesenteric and portal veins (Bown *et al* 2002). The prevention of vascular damage further motivates the need for a good predictor of the extent of necrosis produced by photodynamic therapy, to provide a viable treatment option in these cases. This paper presents an analysis of 15 patients with locally advanced pancreatic cancer treated with photodynamic therapy, and estimates the extent of treatment response based on information derived from contrast CT scans. Robust predictors of treatment response could reduce the risk of damage to healthy tissue, as well as increase the chance of full tumor treatment in pancreatic cancer.

2. Materials and methods

The VERTPAC-01 trial investigated the safety and efficacy of PDT in 15 patients with locally advanced pancreatic adenocarcinoma (Huggett *et al* 2013). Verteporfin was used as the photosensitizer, with benzoporphyrin derivative as the photoactive constituent. Light at 690 nm was delivered via a light-emitting diffusing-cylindrical tip fiber through transcutaneous needles into the tumor lesions. For 13 of the patients, a single 1 cm tip fiber was used. For one patient, three fibers were used of length 2 cm each. For one patient, two fibers were used of length 1 cm each. The energy delivered per cm of fiber length was increased in a dose escalation protocol from 5 J cm⁻¹ for three patients, 10 J cm⁻¹ for three patients, 20 J cm⁻¹ for three patients, and 40 J cm⁻¹ for the remaining six patients.

Figure 1 outlines the imaging, treatment, and follow-up process for the study. High resolution contrast and non-contrast CT scans were acquired approximately 60–90 min prior to treatment for each patient.

The contrast scans were obtained for both arterial and venous phases. In addition to these scans, several low resolution CT scans were acquired about the plane of the tumor location to aid in needle/fiber placement. The limited volume captured by these low resolution scans was chosen to limit radiation dose to the patients. Verteporfin is cleared rapidly, leading to a short period of photosensitivity (Huggett *et al* 2013), and thus patients were treated approximately 60–90 min after administration. Post-treatment high resolution contrast CT scans to identify response were taken 3–5 days after treatment, in arterial and venous phase. The pre-treatment contrast CT scans were used to estimate values for arterial and venous blood content in the pancreas tissue as well as the blood vessels. Venous blood content was calculated as

$$v_{\text{tissue, ven}}/v_{\text{blood, ven}} \quad (1)$$

where $v_{\text{tissue, ven}}$ is the difference between the mean grayscale value in the region of interest in the venous contrast scan and the non-contrast scan, and $v_{\text{blood, ven}}$ is the difference between the mean grayscale value in a major blood vessel (the superior mesenteric is used as reference) in the venous contrast scan and the non-contrast scan. The region of interest is chosen to match the tumor tissue region as accurately as possible. This is done using manual delineation on the pre-treatment contrast CT scans, where the tumor region shows characteristic contrast compared with the surrounding tissue. This approach of calculating venous blood content assumes that the difference value in blood corresponds to 100% blood content, and thus the difference values in tissue regions scale blood content relative to this value. Arterial blood content was calculated similarly using the arterial phase scans. Factors such as body movement and the use

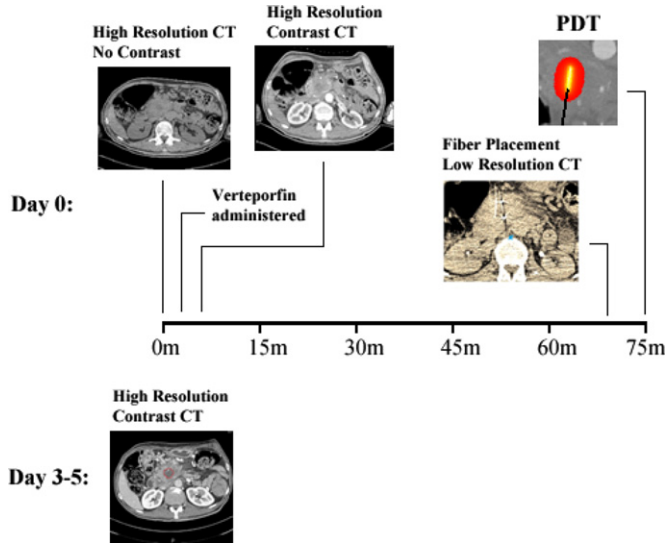

Figure 1. Patient imaging and treatment workflow. The initial two scans are high resolution, pre- and post-contrast. The lower resolution scan shows the fiducial markers on the fiber, evident in the CT scan as two bright spots with star artifacts from x-ray beam hardening. The post-treatment contrast CT scan shows necrotic tissue as a dark area, circled in red on the scan. The scans are all of axial orientation.

of a needle-placement grid placed on the patient caused significant registration differences between pre- and post-contrast CT scans. The high degree of deformation made image registration intractable. Optical heterogeneity in the surrounding pancreatic tissue around the light-emitting fiber caused less than a 1% difference in light dose map calculations as compared with using bulk optical properties in these regions, and so homogeneous optical properties were assigned in these regions using the calculations described above.

To investigate the ability to predict treatment response using light-dose modeling, the CT images were converted into numerical meshes suitable for light propagation calculations. This was accomplished using image processing and mesh creation techniques described in previous work (Jermyn *et al* 2013), which describes how CT scans were used to create 2D masks of tissue types, and subsequently a 3D tetrahedral mesh. All image processing and modeling was done using NIRFAST (Dehghani *et al* 2009, Jermyn *et al* 2012), an open-source light modeling package. Figure 2 shows the tissue segmentation alongside the original medical images for a representative patient, and the resulting tetrahedral mesh. The volume considered contains the pancreas and nearby blood vessels, and was chosen to be large enough to ensure the boundaries have little effect on the light propagation modeling in the regions of interest.

The venous and arterial blood content values were used to estimate optical absorption in the pancreas tissue and blood vessels based on known chromophore extinction spectra and estimates of venous and arterial oxygenation, in the following manner:

$$C_{\text{deoxyHb}} \simeq (1 - R_{\text{SO}_2, \text{ven}}) * (v_{\text{tissue, ven}}/v_{\text{blood, ven}}) + (1 - R_{\text{SO}_2, \text{art}}) * (v_{\text{tissue, art}}/v_{\text{blood, art}}) \quad (2)$$

$$C_{\text{HbO}} \simeq R_{\text{SO}_2, \text{ven}} * (v_{\text{tissue, ven}}/v_{\text{blood, ven}}) + R_{\text{SO}_2, \text{art}} * (v_{\text{tissue, art}}/v_{\text{blood, art}}) \quad (3)$$

$$\mu_a(\lambda = 690 \text{ nm}) = \varepsilon_{\text{water}} * C_{\text{water}} + \varepsilon_{\text{deoxyHb}} * C_{\text{deoxyHb}} + \varepsilon_{\text{HbO}} * C_{\text{HbO}}. \quad (4)$$

Here C_{deoxyHb} and C_{HbO} are the concentration of deoxy-hemoglobin and oxy-hemoglobin respectively. $R_{\text{SO}_2, \text{ven}}$ and $R_{\text{SO}_2, \text{art}}$ are the blood oxygen saturation for venous and arterial

Figure 2. (a) A single axial DICOM slice of the pancreas and surrounding tissue is shown from the pre-treatment contrast CT scans. Bright areas are indicative of contrast enhanced major blood vessels, while the dark areas in the top left and top right are air. (b) Segmentation of the same axial slice into different regions based on tissue type: blue is pancreatic or surrounding tissue, red is blood vessels, and black is air. (c) Rendering of a 3D tetrahedral mesh of the pancreas and surrounding tissue in blue, and blood vessels in red. It is clipped by a plane to visualize the interior of the mesh.

phase, using literature values of 0.70 and 0.99 respectively (Baele *et al* 1982, Miller 1982, Huckabee 1965, Stainsby and Otis 1964, Edwards Lifesciences 2002). ϵ is the molar absorption coefficient for each absorber at the wavelength of light used. Literature values of 0.5 and 0.98 mm^{-1} were used for the reduced scattering coefficient in blood vessels and pancreatic tissue respectively (Wilson *et al* 2009, Sandell and Zhu 2011, Cheong *et al* 1990, Pedersen *et al* 1976). These optical properties were assigned in the numerical mesh and the light distribution from the diffusing-tipped fibers was calculated using NIRFAST, producing a light fluence field around the fiber location. Fluence fields were then converted into maps of light dose by scaling to the total energy distributed for each patient.

The post-treatment CT scans were used to identify the region of necrosis caused by treatment, distinguished as a dark area around the fiber location. Using guidance from radiologist-determined values of the two major diameters of necrosis, the necrotic volume was estimated for each patient. These measurements of the necrotic region were made by multiple radiologists, to ensure accurate necrotic volume estimation.

3. Results

Figure 3(a) shows a representative image for obtaining the necrotic volume for the post-treatment CT scan for one patient. Necrotic volumes determined for all patients, categorized by light energy delivered, are plotted in figure 3(b).

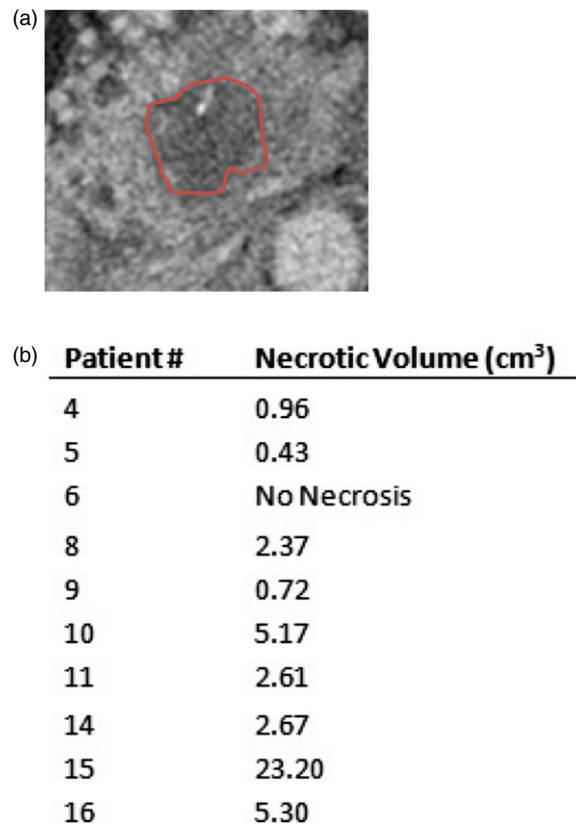

Figure 3. (a) An axial slice of the pancreas from post-treatment CT scans, with the indicated area in the center as necrotic tissue. (b) The volume of the necrotic tissue region is shown for each patient in the study, determined from the segmentations of the post-treatment CT scans.

Figure 4(a) shows a plot of necrotic volume plotted as a function of the venous blood content values derived from contrast CT information. The three patients administered 5 J cm^{-1} energy of light were omitted from analysis because there was no visible necrosis in the post-treatment scans, under the presumption that this energy level was too low to produce necrosis in human tissue. Patient 7, administered 20 J cm^{-1} , was omitted because no pre-treatment arterial scan was acquired for that patient. Patient 12 was omitted because pre-existing necrosis prior to treatment hampered the ability to measure necrosis caused by treatment. These data were re-analyzed by normalizing the necrotic volume based on energy delivered. Normalized necrotic volumes are plotted versus venous blood content in figure 4(b). This approach produces a very high correlation between these parameters ($R^2 = 0.85$). Arterial blood content showed no significant correlation with necrotic volume, giving an R^2 value of 0.22.

The light dose maps produced from light modeling can be used to estimate necrotic volume provided a suitable energy threshold value is determined. In this study, the threshold value is unknown, therefore, we determined the threshold value which exhibited the strongest correlation between predicted and measured volume of necrosis. This value was found to be 0.003 J cm^{-3} , and defines a 3D contour of values greater than the threshold in the 3D light dose maps for each patient, which then defines an estimated volume of necrosis. Figure 5 shows

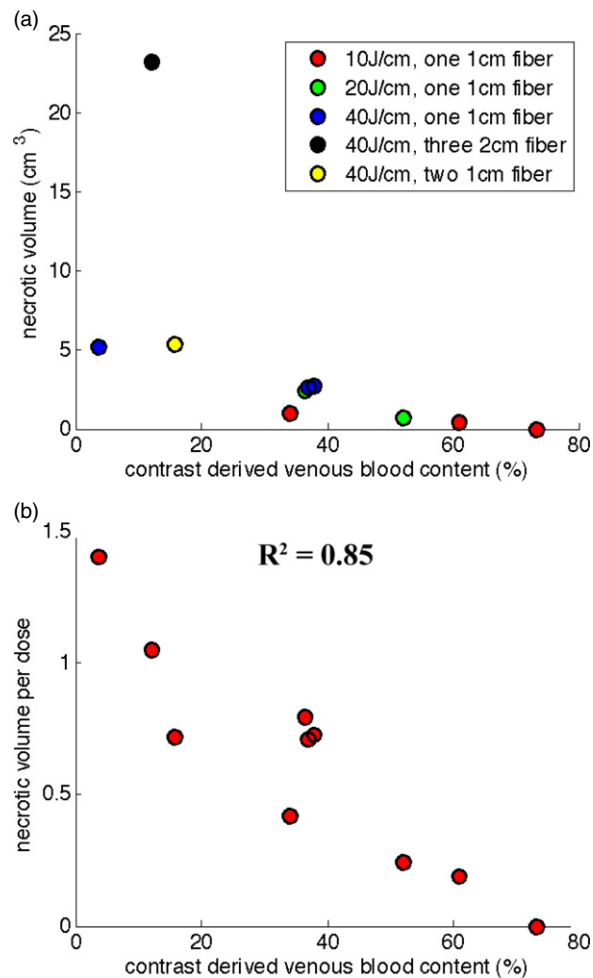

Figure 4. (a) Correlating necrotic volume with venous blood content, as derived from the contrast CT scans. (b) Necrotic volume is normalized as $V/(n \cdot d^3 \cdot \log(E))$, where V is the necrotic volume in cm³, n is the number of fibers used in treatment, d is the fiber size in cm, and E is the energy delivered over the fiber in J cm⁻¹. This is then correlated with the contrast derived venous blood content.

visualizations of the light dose contours in a patient produced by light modeling, for use in estimating necrotic volume. Figure 6 demonstrates the strong correlation between predicted and measured necrotic volume using this value.

4. Discussion

Contrast derived venous blood content shows a high correlation with necrotic volume, with an $R^2 = 0.85$. This suggests that the optical attenuation produced by venous blood content is a dominant factor in treatment response to photodynamic therapy in the pancreas as opposed to photosensitizer concentration. The high negative correlation with venous blood content indicates that drug variation did not have a significant effect on treatment response. This suggests that drug distribution was reasonably uniform. Thus parameters such

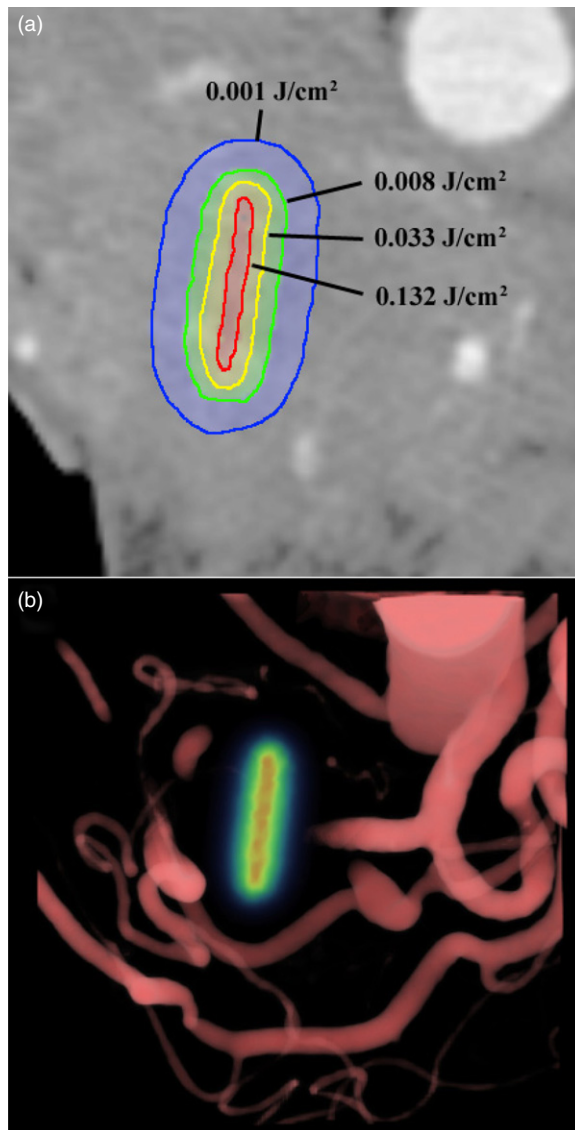

Figure 5. (a) A single axial slice of the pancreas from the pre-treatment CT scans is overlaid with computed contours of light fluence levels around the fiber location. This was simulated using blood content information for tissue absorption from contrast CT. (b) A volume rendering of the blood vessels around the pancreas overlaid with the light dose map in the fiber location, in the same patient. Please see supplementary material at stacks.iop.org/PMB/59/1911/mmedia.

as photosensitizer dose, time interval between administration and treatment, and vascular properties will be important to consider in obtaining a similarly strong correlation in different organs or with different photosensitizers. A strong correlation was observed between the volume of necrosis calculated using this surrogate estimate of venous blood content and standard light modeling tools and that measured by post-treatment CT, with an $R^2 = 0.91$. This observation indicates that light attenuation, specifically that derived from venous blood,

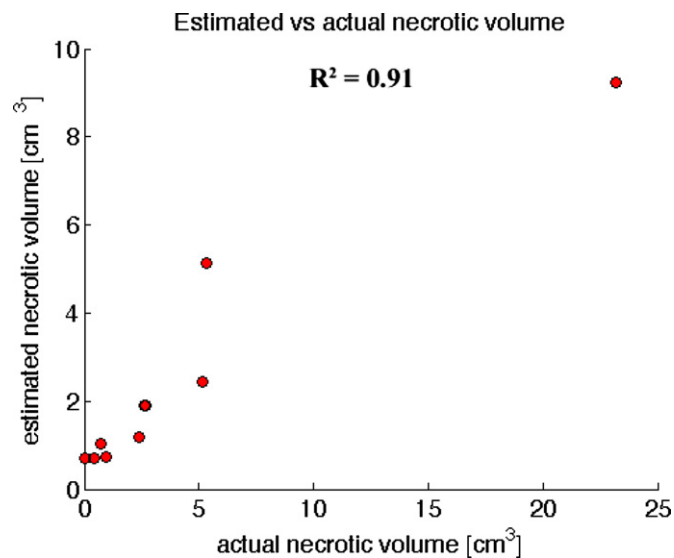

Figure 6. Correlating actual necrotic volume with the estimated necrotic volume from light modeling, using absorption values estimated from contrast CT information and literature values for scattering. A particular energy threshold, 0.003 J cm^{-3} , with the highest correlation was picked to determine the estimated necrotic volume using the contour defined by this threshold.

dictates the treatment volume for this therapy, and implies that this response can be reliably predicted using contrast CT. This would represent a major breakthrough in PDT for pancreas cancer and could facilitate light dose administration tailored to individual patients with significantly less effort than using invasive or time consuming dosimetry measurements.

A prior clinical pilot study for the use of photodynamic therapy with mTHPC in the treatment of pancreatic cancer using similar methods reported necrotic volume and energy delivered for 16 patients (Bown *et al* 2002). In a retrospective analysis of their data, correlating the logarithm of energy delivered versus necrotic volume of their patients resulted in a linear fit with $R^2 = 0.37$. This value was larger than without taking the logarithm, so was the best fit, but still clearly indicates a low linear fit quality. Similarly, correlating the logarithm of energy delivered versus necrotic volume in the VERTPAC-1 study gives $R^2 = 0.67$. Thus, both of these values are considerably weaker than the R^2 values reported herein using contrast CT as a surrogate for the deposited dose. This suggests that there is significant value in using contrast derived venous blood content to aid in predicting necrotic volume produced by treatment, rather than relying on estimates based upon energy delivered. It is important to note that there is often post-treatment swelling associated with photodynamic therapy, a phenomenon which occurs frequently in interstitial procedures. No swelling data was available in this study; however it may be useful to study the effect of swelling on the observed correlations, particularly with regard to calculating necrotic volume from the post-treatment CT scans.

The implications of this study are important, because acceptance of PDT is at least partially limited by the complexity of having to manage drug and light doses separately, and the extreme complexity which can go into dose verification measurements. There have been very complex arrangements to measure drug levels *in vivo*, in several clinical trials, and while scientifically outstanding, are often so complex or expensive that they become inhibitive to advancing the clinical implementation of PDT. The concept tested in this study was to see if simpler clinical

data could provide a surrogate measurement, and this seems to be the case. The surrogate measurement here appears correlated to blood volume, which is not well defined, but suggests that perhaps the attenuation from light is the major factor. One might think that higher blood volume would lead to better drug perfusion of the tumor, yet if that were true the tumors with higher blood volume might have more treatment effect. Since the opposite seems to be true here, this indicates that drug perfusion is a minor factor in the planning of treatment delivery, and so measurement of this parameter might be neglected in future work. Light delivery is hypothesized to be the dominant factor, and so a future prospective study might investigate delivering more light to those tumors which have higher venous contrast. This would test if the light delivery is the limiting factor, and lead to better treatment efficacy for more perfused tumors.

5. Conclusion

In summary, information from contrast CT provides the opportunity to assist in pre-treatment planning for photodynamic therapy of pancreatic cancer. Contrast derived venous blood content displays a significant correlation with necrotic volume, with high correlation, indicating that light attenuation is the dominant factor in treatment response in the pancreas. Concomitantly, light modeling has the ability to determine this contribution and possibly yield further improvement in estimating necrotic volume, with an R^2 value of 0.91. Due to the presence of important structures in and around the pancreas, such as major blood vessels and the stomach wall, predicting the extent of necrosis is valuable in avoiding damage to these structures. Estimation of treatment response will also provide more confidence in treating the entire tumor, which will potentially improve the efficacy of this minimally invasive and nontoxic alternative to surgery for treating locally advanced cancer in the pancreas.

Acknowledgments

This work has been funded by P01 CA84203 (TH, BWP, SPP, MJ), RO1 CA132750 (BWP, HD, SCD, MJ), Department of Defense award W81XWH-09-1-0661 (SCD), and a Neukom Graduate Fellowship (MJ). Funds were also received from the National Institute for Health Research, University College London Hospital's Biomedical Research Centre.

References

- Baele P L, McMichan J C, Marsh H M, Sill J C and Southorn P A 1982 Continuous monitoring of mixed venous oxygen saturation in critically ill patients *Anesth. Analg.* **61** 513–7
- Barr H, Tralau C J, Boulos P B, MacRobert A J, Tilly R and Bown S G 1987 The contrasting mechanisms of colonic collagen damage between photodynamic therapy and thermal injury *Photochem. Photobiol.* **46** 795–800
- Berenbaum M C, Bonnett R and Scourides P A 1982 *In vivo* biological activity of the components of haematoporphyrin derivative *Br. J. Cancer* **45** 571–81
- Betrouni N, Lopes R, Puech P, Colin P and Mordon S 2011 A model to estimate the outcome of prostate cancer photodynamic therapy with TOOKAD Soluble WST11 *Phys. Med. Biol.* **56** 4771–83
- Bown S G, Rogowska A Z, Whitelaw D E, Lees W R, Lovat L B, Ripley P, Jones L, Wyld P, Gillams A and Hatfield W R 2002 Photodynamic therapy for cancer of the pancreas *Gut* **50** 549–57
- Cheong W, Prah S A and Welch S J 1990 A review of the optical properties of biological tissues *IEEE J. Quantum Electron.* **26** 2166
- Dehghani H, Eames M E, Yalavarthy P K, Davis S C, Srinivasan S, Carpenter C M, Pogue B W and Paulsen K D 2009 Near infrared optical tomography using NIRFAST: algorithm for numerical model and image reconstruction *Commun. Numer. Methods Eng.* **25** 711–32

- Edwards Lifesciences 2002 *Understanding Continuous Mixed Venous Oxygen Saturation (SvO₂) Monitoring with the Swan–Ganz Oximetry TD System* 2nd Edn (Irvine, CA: Edwards Lifesciences)
- Haider M A *et al* 2007 Prostate gland: MR imaging appearance after vascular targeted photodynamic therapy with palladium-bacteriopheophorbide *Radiology* **244** 196–204
- Hariharan D, Saied A and Kocher H M 2008 Analysis of mortality rates for pancreatic cancer across the world *HPB (Oxford)* **10** 58–62
- Howlader N *et al* 2012 SEER cancer statistics review (Bethesda, MD: National Cancer Institute)
- Huckabee W 1965 Metabolic consequences of chronic hypoxia *Ann New York Acad. Sci.* **121** 723–30
- Huggett M T, Jermyn M, Gillams A, Mosse S, Kent E, Bown S G, Hasan T, Pogue B W and Pereira S P 2013 Photodynamic therapy of locally advanced pancreatic cancer (VERTPAC study): final clinical results *Proc. SPIE* **8568** 8568–49
- Jermyn M, Davis S C, Dehghani H, Huggett M, Hasan T, Pereira S P and Pogue B W 2013 Photodynamic therapy light dose analysis of a patient based upon arterial and venous contrast CT scan information *Proc. SPIE* **8568** 85680Z–6
- Jermyn M, Pogue B W, Ghadyani H, Davis S C, Mastanduno M and Dehghani H 2012 A user-enabling visual workflow for near-infrared light transport modeling in tissue *OSA Technical Digest* (Optical Society of America) paper BW1A.7
- Miller M 1982 Tissue oxygenation in clinical medicine: an historical review *Anesth. Analg.* **61** 527–35
- Patterson M S, Wilson B C and Graff R 1990 *In vivo* tests of the concept of photodynamic threshold dose in normal rat liver photosensitized by aluminum chlorosulphonated phthalocyanine *Photochem. Photobiol.* **51** 343–9
- Pedersen G D, McCormick N J and Reynolds L O 1976 Transport calculations for light scattering in blood *Biophys. J.* **16** 199–207
- Potter W R 1989 PDT dosimetry and response *Photodynamic Therapy: Mechanisms* (Bellingham, WA: SPIE Optical Engineering Press) pp 88–99
- Sandell J L and Zhu T C 2011 A review of *in-vivo* optical properties of human tissues and its impact on PDT *J. Biophoton.* **4** 773–87
- Stainsby W and Otis A 1964 Blood flow, blood oxygen tension, oxygen uptake and oxygen transport in skeletal muscle *Am. J. Physiol.* **206** 858–66
- van Gemert J C, Berenbaum M C and Gijsberg G H M 1985 Wavelength and light-dose dependence in tumour phototherapy with haematoporphyrin derivative *Br. J. Cancer* **52** 43–49
- Weishaupt K R, Gomer C J and Dougherty T J 1976 Identification of singlet oxygen as the cytotoxic agent in photo-inactivation of a murine tumor *Cancer Res.* **36** 2325–9
- Wilson B C and Patterson M S 1986 The physics of photodynamic therapy *Phys. Med. Biol.* **31** 327–60
- Wilson R H, Chandra M, Scheiman J, Simeone D, McKenna B, Purdy J and Mycek M 2009 Optical spectroscopy detects histological hallmarks of pancreatic cancer *Opt. Express* **17** 17502